Use of Computed Tomography to Detect Postoperative Changes After Lichtenstein Inguinal Hernia Repair

Lichtenstein İnguinal Herni Onarımı Sonrası Postoperatif Değişikliklerin Saptanmasında Bilgisayarlı Tomografinin Kullanımı

Mustafa HASBAHÇECİ¹, Cengiz EROL²

¹Department of General Surgery, Bezmialem Vakif University Faculty of Medicine, Istanbul, Turkey ²Department of Radiology, Istanbul Medipol University, Istanbul, Turkey

ABSTRACT

Objective: This study aimed to evaluate the effect of computed tomography to visualize the post-operative changes after Lichtenstein inguinal hernia repair.

Methods: Patients with Lichtenstein inguinal hernia repair and post-operative computed tomography scans were included. There were 11 male patients with 14 hernias; the mean age was 63.9±9.2 years. Time interval between inguinal hernia repair and imaging was 186±70 days (median, 211 days). After multiplanar reformatting, images were reviewed with respect to the postoperative changes and visualization of anatomic structures that were found in the inguinal region.

Results: The inferior epigastric artery and vein, inguinal ligament, spermatic cord, and pubic tubercle were clearly detected in all the males. Small fluid collections were observed only during early post-operative period in two patients (14.3%). Minimal thickening of the inguinal ligament with fatty streaks and completely normal appearance were present in eight (57%) and six (43%) inguinal regions, respectively.

Conclusion: Multiplanar reformatting helps physicians in visualizing the inguinal anatomy in the patients with hernia post surgery. Lichtenstein inguinal hernia repair may be regarded as the gold standard technique for inguinal hernia repair because of the lack of any destructive anatomical changes.

Keywords: Inguinal hernia, computed tomography, Lichtenstein hernia repair

ÖZET

Amaç: Bu çalışmanın amacı Lichtenstein inguinal herni onarımı sonrası oluşan postoperatif değişikliklerin görüntülenmesindeki bilgisayarlı tomografi etkisini değerlendirmektir.

Yöntemler: Lichtenstein inguinal herni onarımı yapılan ve postoperatif bilgisayarlı tomografi taraması olan hastalar dahil edildi. Yaş ortalaması 63,9±9,2 yıl olan 11 erkek hastanın toplam 14 fıtık bölgesi vardı. Inguinal herni onarımı ve görüntüleme arasında geçen süre 186±70 gün (ortanca 211 gün) idi. Çok düzlemli yeniden biçimlendirme sonrası, görüntüler postoperatif değişiklikler ve inguinal bölgede bulunan anatomik yapıların görüntülenmesi açısından incelendi.

Bulgular: İnferior epigastrik arter ve ven, inguinal ligament, spermatik kord ve pubik türkül her hastada net bir şekilde tespit edildi. Küçük sıvı koleksiyonları iki hastada (%14,3) sadece ameliyat sonrası erken dönemde görüldü. Yağlı çizgilenme ile birlikte inguinal ligamentte minimal kalınlaşma ve tamamen normal görünüm sırası ile sekiz (%57) ve altı (%43) inguinal bölgede görüldü.

Sonuç: Çok düzlemli yeniden biçimlendirme hekimlere inguinal herni cerrahisi sonrası hastaların inguinal anatomisinin görüntülenmesine yardımcı olur. Lichtenstein inguinal herni onarımı, kalıcı anatomik değişikliklerin olmaması nedeniyle inguinal herni onarımı için altın standart teknik olarak kabul edilebilir.

Anahtar Sözcükler: İnguinal herni, bilgisayarlı tomografi, Lichtenstein herni onarımı

Introduction

Inguinal hernia repair as a frequent condition is one of the most commonly performed operations in the practice of general surgery worldwide (1, 2). Among the several different types of operations, Lichtenstein inguinal hernia repair has been performed for the repair of inguinal hernia with great success since 1984 (3).

It has been known that the use of imaging techniques in diagnosis or the differentiation of inguinal hernia is limited (4, 5). Although there have been several reports with regard to the radiological changes during the development of inguinal hernia or imaging findings after totally endoscopic pre-peritoneal inguinal hernia repair, the visualization of the anatomic structures after Lichtenstein hernia repair and the imaging findings of the inguinal region have not yet been studied

Address for Correspondence / Yazışma Adresi: Mustafa Hasbahçeci; Department of General Surgery, Bezmialem Vakif University Faculty of Medicine, Istanbul, Turkey. Phone: +90 212 453 17 00 E-mail: hasbahceci@yahoo.com

©Copyright 2015 by Bezmialem Vakif University - Available online at www.bezmialemscience.org ©Telif Hakkı 2015 Bezmialem Vakif Üniversitesi - Makale metnine www.bezmialemscience.org web sayfasından ulaşılabilir. in detail (6). In this study, we aimed to describe the spectrum of post-operative computed tomography (CT) findings in patients who have undergone Lichtenstein inguinal hernia repair.

Methods

The study was approved by the institutional review board. An approval by an ethics committee and informed patient consent were not required because of its retrospective design and because it did not include patients' data, respectively.

Patients

Between September 2005 and February 2012, the subjects included 11 male patients with 14 hernias (mean age, 63.9±9.2 years) with CT images after Lichtenstein inguinal hernia repair detected using cross-reference with Hospital and Radiology Information Systems. Presence of the operation and post-operative CT scan in the same patient was regarded as the inclusion criteria. The CT images were taken either for unrelated reasons except inguinal hernia or at the discretion of the surgeon. The mean time interval between inguinal hernia repair and CT was 186±70 days (median 211 days). All the stored images of the

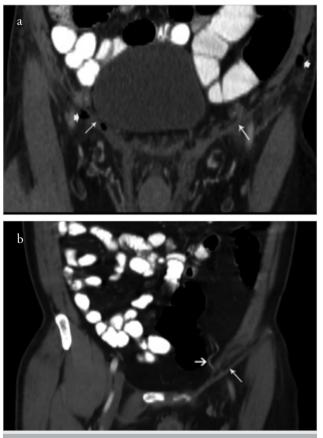

Figure 1. a, b. Coronal reformatted (a) image shows bilateral intact inguinal ligament (arrows at both sides) with peri-ligamentous edema and air (arrowheads at both sides) observed 2 days after bilateral inguinal hernia repair, coronal reformatted (b) CT image of another patient who was operated for inguinal hernia 2 years ago shows normal appearing left inguinal ligament (thin arrow) coursing between pubic tubercle and iliac spine, and the inferior epigastric vessels (thick arrow)

identified patients in the picture archiving and communication system (PACS; GE Healthcare, Milwaukee, Wisconsin, USA) were reviewed by one radiologist.

Evaluation and imaging techniques

All abdominal CT examinations were performed with a 64-detector CT scanner (Lightspeed VCT; GE Healthcare, Milwaukee, Wisconsin, USA). CT examinations were performed with oral and intravenous contrast medium. All images were reconstructed as 2.5-mm axial sections and sent to the PACS. Stored image data sets in the PACS were analyzed again for the study group.

Axial images were reformatted to sagittal, coronal, and oblique planes; scans of each patient were reviewed with regard to the inguinal ligament, inferior epigastric artery, inferior epigastric vein, pubic tubercle, and spermatic cord. The collected data were compiled in an electronic database (Microsoft Excel for Windows, Microsoft Corporation, Redmond, WA). Continuous variables were expressed as mean±standard deviation and as the median value, if necessary. Categorical variables were expressed as frequencies with percentages.

Results

In the study group, anatomic landmarks including the inferior epigastric artery, vein, inguinal ligament, spermatic cord, and pubic tubercle were clearly detected in all patients. Small fluid collections were observed only in two hernias (14.3%) in whom CT scans were taken during the early post-operative period (post-operative days 2 and 5; Figure 1a). Minimal thickening of the inguinal ligament with post-operative changes including fatty st reaks around it (Figure 1b) and completely normal appearance were present in eight (57%) and six (43%) inguinal regions, respectively. Recurrence was detected only in one patient.

Discussion

Although the classification of inguinal hernia is usually based on the findings obtained during pre-operative physical examination and surgical repair, new technology with multiplanar reformatting helps to produce high-resolution sagittal, coronal, and oblique images in any plane from raw axial images by facilitating the visualization of relevant anatomic structures (4, 7-9). It has been reported that the inferior epigastric artery is detectable in more than 90% of all inguinal hernia patients, particularly on unenhanced computed tomography examinations using multiplanar reformatting (1, 8). In this study, it was also possible to visualize the inferior epigastric artery as well as the vein, inguinal ligament, spermatic cord, and the pubic tubercle in all the cases. It is believed that it could be accomplished with the use of multiplanar reformatting technique. However, radiation exposure and higher cost are important issues for the patient with an inguinal hernia. Therefore, CT scans were performed only for unrelated causes, except inguinal hernia.

In the literature, there is a limited number of studies dealing with post-operative changes after Lichtenstein tension-free inguinal hernia repair. Appearance of polypropylene mesh as a line with similar CT attenuation to adjacent muscle or lowdensity band-like structures adjacent to slightly hyperdense reactive tissue has been reported (2, 5, 6, 10, 11). In a study by Crespi, it has been reported that on performing ultrasonography, the mesh appeared as a linear hyperechoic image measuring approximately 2 mm in thickness, with posterior acoustic shadow and a finely irregular surface. However, it was possible to visualize the prosthetic mesh in 2 out of 8 patients with CT (6). In accordance with these findings, it was impossible to observe the polypropylene mesh in the inguinal area during the late post-operative period in contrast to the early post-operative changes. In 8 of 14 hernias in the present study, we could only detect the minimal thickening of the inguinal ligament and fatty streaks around the ligament as an indirect sign of mesh implantation. To overcome the problem of visibility of meshes, iron-loaded meshes were used during magnetic resonance imaging (5). It is believed that these types of approaches are used only with scientific purposes without benefit to the patients.

Small fluid collections in front of the meshes were detected in patients in whom CT was performed at the early post-operative period (days 2 and 5). Incidence of fluid collections after inguinal hernia repair was reported to be between 0% and 17% (2, 8, 9). This type of fluid collection, either seroma or hematoma, should not be interpreted as the recurrence of hernia because of their similar appearances. Differentiation of post-operative inguinal hematoma or seroma from the recurrence can be performed by serial physical examinations and by the use of ultrasonography or CT.

A thickened spermatic cord is another relatively common finding in the immediate post-operative period and restoration to the normal size is usually observed during the followup (10). It was also shown that visualization of the important anatomic landmarks with their normal appearances after Lichtenstein inguinal hernia repair could be possible in all cases. In the light of these findings, it has been concluded that this type of hernia repair does not cause any destructive anatomical changes in the inguinal region. Therefore, Lichtenstein inguinal hernia repair may be accepted as the gold standard technique from the anatomical point of view. However, studies focusing on post-operative changes after totally extra-peritoneal and trans-abdominal hernia repairs are also lacking to compare the effect of different surgical techniques.

Hernia repair frequently includes the implantation of a prosthetic mesh that may cause some specific complications, including the formation of meshoma and/or pelvic pseudo lesions as well as the migration of the meshes to other abdominal organs (2, 6, 10-13). In one study, it has been reported that there were nine complications with regard to the repair or the mesh detected by ultrasound in 14 patients (6). Although the time period for this evaluation was unknown, it is expected to encounter fewer complications after Lichtenstein hernia repair. Besides the presence of one small recurrence in an asymptomatic patient, severe complications related with meshes including meshoma and pelvic pseudo lesion were absent in our patients.

Study limitations

There were some limitations belonging to our study. Retrospective design and small number of cases were the major limitations.

Conclusion

Although radiation exposure and higher cost should be regarded as the factors that should be avoided while taking CT in all cases, multiplanar reformatting helps physicians to understand the inguinal anatomy in patients with inguinal hernia during post-operative periods in the selected patients. Because of the lack of any destructive anatomical changes after Lichtenstein inguinal hernia repair, it may be regarded as the gold standard technique for inguinal hernia repair from the anatomical point of view. However, future prospective studies comparing different types of hernia repairs are needed.

Ethics Committee Approval: Due to the retrospective nature of this study, ethics committee approval was waived.

Informed Consent: Due to the retrospective nature of this study, informed consent was waived.

Peer-review: Externally peer-reviewed.

Author Contributions: Concept - M.H., C.E.; Design - M.H., C.E.; Supervision - M.H., C.E.; Funding - M.H., C.E.; Materials - M.H., C.E.; Data Collection and/or Processing - M.H., C.E.; Analysis and/or Interpretation -M.H., C.E.; Literature Review - M.H., C.E.; Writer - M.H.; Critical Review - M.H., C.E.

Conflict of Interest: The authors declared no conflict of interest.

Financial Disclosure: The authors declared that this study has received no financial support.

Etik Komite Onayı: Retrospektif inceleme olduğundan etik onay alınmamıştır.

Hasta Onamı: Retrospektif inceleme olduğundan hasta onamı alınmamıştır.

Hakem Değerlendirmesi: Dış bağımsız.

Yazar Katkıları: Fikir - M.H., C.E.; Tasarım - M.H., C.E.; Denetleme - M.H., C.E.; Kaynaklar - M.H., C.E.; Malzemeler - M.H., C.E.; Veri toplanması ve/veya işlemesi - M.H., C.E.; Analiz ve/veya yorum - M.H., C.E.; Literatür taraması - M.H., C.E.; Yazıyı yazan - M.H.; Eleştirel inceleme - M.H., C.E.

Çıkar Çatışması: Yazarlar çıkar çatışması bildirmemişlerdir.

Finansal Destek: Yazarlar bu çalışma için finansal destek almadıklarını beyan etmişlerdir.

References

 Delabrousse E, Denue PO, Aubry S, Sarliève P, Mantion GA, Kastler BA. The pubic tubercle: a CT landmark in groin hernia. Abdom Imaging 2007; 32: 803-6. [CrossRef]

- Yeung VH, Pearl JM, Coakley FV, Joe BN, Westphalen AC, Yeh BM. Computed tomographic appearance of Prolene Hernia System and polypropylene mesh plug inguinal hernia repair. J Comput Assist Tomogr 2008; 32: 529-32. [CrossRef]
- Amid PK. Lichtenstein tension-free hernioplasty: its inception, evolution, and principles. Hernia 2004; 8: 1-7. [CrossRef]
- Cherian PT, Parnell AP. The diagnosis and classification of inguinal and femoral hernia on multisection spiral CT. Clin Radiol 2008; 63: 184-92. [CrossRef]
- Hansen NL, Barabasch A, Distelmaier M, Ciritsis A, Kuehnert N, Otto J, et al. First in-human magnetic resonance visualization of surgical mesh implants for inguinal hernia treatment. Invest Radiol 2013; 48: 770-8.[CrossRef]
- Crespi G, Giannetta E, Mariani F, Floris F, Pretolesi F, Marino P. Imaging of early postoperative complications after polypropylene mesh repair of inguinal hernia. Radiol Med 2004; 108: 107-15.
- Kitami M, Takase K, Tsuboi M, Rikimaru Y, Hakamatsuka T, Yamada T, et al. Differentiation of femoral and inguinal hernias on the basis of anteroposterior relationship to the inguinal ligament on multidimensional computed tomography. J Comput Assist Tomogr 2009; 33: 678-81. [CrossRef]

- Cherian PT, Parnell AP. Radiologic anatomy of the inguinofemoral region: insights from CT. AJR Am J Roentgenol 2007; 189: W177-83. [CrossRef]
- Shizukuishi T, Abe K, Takahashi M, Sakaguchi M, Aizawa T, Narata M, et al. Inguinal bladder hernia: multi-planar reformation and 3-D reconstruction computed tomography images useful for diagnosis. Nephrology (Carlton) 2009; 14: 263. [CrossRef]
- Parra JA, Revuelta S, Gallego T, Bueno J, Berrio JI, Fariñas MC. Prosthetic mesh used for inguinal and ventral hernia repair: normal appearance and complications in ultrasound and CT. Br J Radiol 2004; 77: 261-5. [CrossRef]
- Chernyak V, Rozenblit AM, Patlas M, Kaul B, Milikow D, Ricci Z. Pelvic pseudolesions after inguinal hernioplasty using prosthetic mesh: CT findings. J Comput Assist Tomogr 2007; 31: 724-7. [CrossRef]
- Aganovic L, Ishioka KM, Hughes Cassidy F, Chu PK, Cosman BC. Plugoma: CT findings after prosthetic plug inguinal hernia repairs. J Am Coll Surg 2010; 211: 481-4. [CrossRef]
- Downey DM, DuBose JJ, Ritter TA, Dolan JP. Validation of a radiographic model for the assessment of mesh migration. J Surg Res 2011, 166: 109-13. [CrossRef]