

DOI: 10.14235/bs.2018.2207

Manuscript Type: Case Report

Turkish Title: Normokalsemik Seyreden Psödohipoparatiroidizm TİP I A

Turkish Running Head: Normokalsemik Php TİP I A

Title: Pseudohypoparathyroidism TYPE I A with Normocalcemia

Running Head: PHP TYPE I A with Normocalcemia

Authors: Esra KUTLU¹ İlker Tolga ÖZGEN¹ Yaşar CESUR² Gözde YEŞİL³

Institutions: ¹Department of Child Endocrinology, Bezmialem Vakif University School of Medicine, İstanbul, Türkiye

²Department of Child Endocrinology and Metabolism, Bezmialem Vakif University School of Medicine, İstanbul, Türkiye

³Department of Medical Genetics, Bezmialem Vakif University School of Medicine, İstanbul, Türkiye

Address for Correspondence: Esra KUTLU

E-mail: esrakutlu07@gmail.com

Cite this article as: Kutlu E, Özgen İT, Cesur Y, Yeşil G. PSEUDOHYPOPARATHYROIDISM TYPE I A WITH NORMOCALCEMIA. Bezmialem Science 2018. DOI: 10.14235/bs.2018.2207

This article has been accepted for publication and undergone full peer review but has not been through the copyediting, typesetting, pagination and proofreading process, which may lead to differences between this version and the Version of Record. Please cite this article as: Kutlu E, Özgen İT, Cesur Y, Yeşil G. PSEUDOHYPOPARATHYROIDISM TYPE I A WITH NORMOCALCEMIA. Bezmialem Science 2018. DOI: 10.14235/bs.2018.2207

©Copyright 2018 by Bezmialem Vakif University - Available online at www.bezmialemscience.org

Öz

Psödohipoparatiroidizm (PHP); parathormon hedef organ direnci olan, hipokalsemi, hiperfosfatemi ve kan parathormon (PTH) yüksekliği ile karakterize heterojen bir hastalık grubudur. Albright'ın herediter osteodistrofisi olarak da adlandırılan tip Ia'da tipik fenotipik bulgular ve ek hormon dirençleri de görülebilmektedir. Kısa boy, obezite, yuvarlak yüz, basık burun kökü, kısa metakarplar ve hafif mental retardasyon gibi Albright'ın herediter osteodistrofisinin tipik bulguları olan kız hastamız 8 yıl 9 aylık idi. Biokimyasal tetkiklerinde normal kalsiyum ve fosfor düzeylerine rağmen yükselmiş PTH düzeyi ve hipotiroidizm saptandı. Hastanın klinik ve laboratuvar bulguları normokalsemik seyreden PHP tip Ia ile uyumlu bulundu. Guanin bağlayıcı protein (G protein), alfa subunit 1 (GNAS 1) geni dizi analizi sonucunda daha önce PHP tip Ia'lı olguda bildirilen C-308T>C(p1103T) değişimi saptandı. Burada PHP tip Ia'da kan kalsiyum ve fosfor düzeylerinin normal saptanabileceğini vurgulamak istedik.

Anahtar Kelimeler: Psödohipoparatiroidizm, Albright herediter osteodistrofisi, Normokalsemi, Kısa boy

This article has been accepted for publication and undergone full peer review but has not been through the copyediting, typesetting, pagination and proofreading process, which may lead to differences between this version and the Version of Record. Please cite this article as: Kutlu E, Özgen İT, Cesur Y, Yeşil G. PSEUDOHYPOPARATHYROIDISM TYPE I A WITH NORMOCALCEMIA. Bezmialem Science 2018. DOI: 10.14235/bs.2018.2207

©Copyright 2018 by Bezmialem Vakif University - Available online at www.bezmialemscience.org

Abstract

Pseudohypoparathyroidism (PHP) is a heterogeneous group of disorder with parathormone target organ resistance, characterized by hypocalcemia, hyperphosphatemia and high blood parathormone (PTH). Typical phenotypic symptoms and additional hormonal resistance can be observed in type Ia, which is also known as Albright hereditary osteodystrophy. Our patient was an eight-year and nine-month old girl with typical Albright's hereditary osteodystrophy phenotype including short stature, obesity, round face, low nasal bridge, shortened metacarpals, and mild mental retardation. In her biochemical examination, high PTH level and hypothyroidism is detected in spite of normal calcium and phosphor levels. As a result of clinic and laboratory tests, the findings were consistent with PHP type Ia with normocalcemia. In her guanine nucleotide binding protein (G protein), alpha stimulating activity polypeptide 1 (*GNAS 1*) gene serial analysis, C-308T>C (p1103T) transformation was detected, which was previously reported in a PHP type Ia patient. In this report, we've aimed to emphasize the fact that calcium and phosphor level in the blood of the patient with PHP type Ia can be measured normal.

Keywords: Pseudohypoparathyroidism, Albright hereditary osteodystrophy, Normocalcemia, Short stature



This article has been accepted for publication and undergone full peer review but has not been through the copyediting, typesetting, pagination and proofreading process, which may lead to differences between this version and the Version of Record. Please cite this article as: Kutlu E, Özgen İT, Cesur Y, Yeşil G. PSEUDOHYPOPARATHYROIDISM TYPE I A WITH NORMOCALCEMIA. *Bezmialem Science* 2018. DOI: 10.14235/bs.2018.2207

©Copyright 2018 by Bezmialem Vakif University - Available online at www.bezmialemscience.org

INTRODUCTION

Pseudohypoparathyroidism (PHP) is an autosomal dominant disorder, which occurs with parathormone target organ resistance resulting from guanine nucleotide binding protein (G protein), alpha stimulating activity polypeptide 1 (*GNAS1*) gene mutation. It is characterized by hypocalcemia, hyperphosphatemia and elevated PTH levels (1). The disorder occurs as a result of maternal transmission of the mutation. As Gs alpha protein activity is necessary for other hormones such as thyroid-stimulating hormone (TSH), luteinizing hormone (LH), follicle-stimulating hormone (FSH), and gonadotropin-releasing hormone (GnRH), growth hormone-releasing hormone (GHRH), the resistances against these hormones may also exist (6,7,9,11,13). Characteristic phenotypic features such as short stature, obesity, round face, low nasal bridge, shortened metacarpals, shortness and thickness in distal phalanges, subcutaneous calcifications, polyostotic fibrous dysplasia, developmental delay, and besides, mental retardation can be observed in these patients (1, 8). This phenotype is named as Albright hereditary osteodystrophy (AHO).

Some cases with PHP type Ia are present with heterogeneity in terms of their phenotypical and biochemical characteristics (10, 12, 14, 15). In this paper, an eight-year and nine-month old female case with normocalcemic PHP type Ia is reported.

This article has been accepted for publication and undergone full peer review but has not been through the copyediting, typesetting, pagination and proofreading process, which may lead to differences between this version and the Version of Record. Please cite this article as: Kutlu E, Özgen İT, Cesur Y, Yeşil G. PSEUDOHYPOPARATHYROIDISM TYPE I A WITH NORMOCALCEMIA. *Bezmialem Science* 2018. DOI: 10.14235/bs.2018.2207

CASE REPORT

Eight-year and nine-month old female patient was admitted to the hospital with the complaint of short stature presented with a height of 117.2cm (<3p, -2.5 SDS) and weight of 28.9 kg (50-75p, 0.124 SDS). Term, birth weight and birth height were 3100 gr (25-50 p) and 50 cm (50-75 p) respectively. Her parents was third-degree relatives. The father's and mother's heights were 165 cm (-1.65 SDS), and 135.9 cm (-4.2 SDS) respectively. She had healthy four siblings. Her physical examination at presentation showed a short stature, obesity, round face, low nasal bridge, and shortened metacarpals (picture 1 and 2). Her pubertal stage was in tanner phase 1. She was evaluated as mentally retarded in a mild degree.

Skeletal maturation assessment by direct hand wrist radiography revealed shortened metacarpals and metatarsals (picture 3) and her bone age was consistent with her age. Her thyroid ultrasonography and cranial magnetic resonance imaging were both reported as normal.

Hypothyroidism and elevated PTH levels with normocalcemia and normal 25 OH vitamin D levels were detected in her laboratory tests. Laboratory findings results including complete blood counts, biochemical parameters, TSH, free T4, calcium, phosphorus, alkaline phosphatase PTH level 25-hydroxyvitamin D insulin like growth factor 1(IGF-1) were given in table 1.

As a result of clinic and laboratory tests, the findings were consistent with PHP type Ia with hypothyroidism and normocalcemia, her GNAS gene sequencing analysis was performed; C-308T>C (p1103T) transformation was detected, which was previously reported in PHP type Ia patient. Oral L-thyroxine treatment was initiated to the patient. Her growth velocity and calcium and phosphorus levels are still on follow-up.

This article has been accepted for publication and undergone full peer review but has not been through the copyediting, typesetting, pagination and proofreading process, which may lead to differences between this version and the Version of Record. Please cite this article as: Kutlu E, Özgen İT, Cesur Y, Yeşil G. PSEUDOHYPOPARATHYROIDISM TYPE I A WITH NORMOCALCEMIA. *Bezmialem Science* 2018. DOI: 10.14235/bs.2018.2207

DISCUSSION

Pseudohypoparathyroidism Ia is the most prevalent PHP type. Along with typical phenotypic findings, cases showing heterogeneity have also been reported (16-18). Our patient had typical AHO phenotypes. Transport system which is sensitive to parathormone consists of three sections namely receptor, adenyl cyclase and protein G. The GNAS gene encodes the alpha-stimulatory subunit (Gs) of the intracellular G protein, which stimulates the production of cAMP under certain physiologic conditions (8). Gs alpha protein activity in PHP-Ia is low as a result of GNAS 1 gene mutation therefore, sufficient c-AMP response to PTH cannot occur in receptor level (2-5). Resistance to other hormones which use protein G as a second messenger, may also be observed. Moreover, the most common resistance is observed against TSH, which affects more than 90% of PHP type Ia patients (19, 20). Previous reports have shown hypothyroidism may be the first manifestation of PHP type Ia in absence of hypocalcemia and elevated PTH levels (10-21). In our case, hypothyroidism with elevated TSH and decreased sT4 levels is detected.

The characteristic findings of the disorder are hypocalcemia, hyperphosphatemia and high level of PTH. However, previously normocalcemic cases have also been reported (14, 22-24). Tamada et al. reported a case with R358H mutation with normocalcemia (24). We have detected C-308T >C (p1103T) change in our case. The mechanism behind the fact of normocalcemia cannot be explained completely. It is proposed that normal serum calcium concentrations in these patients may be explained by the presence of normal bone responsiveness to PTH (14, 25, 26). Further studies are needed on this issue.

This article has been accepted for publication and undergone full peer review but has not been through the copyediting, typesetting, pagination and proofreading process, which may lead to differences between this version and the Version of Record. Please cite this article as: Kutlu E, Özgen İT, Cesur Y, Yeşil G. PSEUDOHYPOPARATHYROIDISM TYPE I A WITH NORMOCALCEMIA. *Bezmialem Science* 2018. DOI: 10.14235/bs.2018.2207

In conclusion, we have presented a PHP type Ia patient with normocalcemia and hypothyroidism caused by C-308T >C (p1103T) change in the GNAS gene. In children with hypothyroidism without apparent etiology, GNAS1 gene mutations should be also considered even calcium levels are normal.

REFERENCES

- 1-Albright, F., Burnett, C. H., Smith, P. H., Parson, W. Pseudo-hypoparathyroidism--an example of 'Seabright-Bantam syndrome': report of three cases. *Endocrinology* 30: 922-932, 1942
- 2-Bastepe M, Jüppner H. GNAS locus and pseudohypoparathyroidism. *Horm Res* 2005; 63:65.
- 3-Spiegel AM, Weinstein LS, Shenker A. Abnormalities in G protein-coupled signal transduction pathways in human disease. *J Clin Invest* 1993; 92:1119.
- 4-Ahmed SF, Dixon PH, Bonthron DT, et al. GNAS1 mutational analysis in pseudohypoparathyroidism. *Clin Endocrinol (Oxf)* 1998; 49:525.
- 5-Nakamoto JM, Sandstrom AT, Brickman AS, et al. Pseudohypoparathyroidism type Ia from maternal but not paternal transmission of a Gsalpha gene mutation. *Am J Med Genet* 1998; 77:261.
- 6-Levine MA, Downs RW Jr, Moses AM, et al. Resistance to multiple hormones in patients with pseudohypoparathyroidism. Association with deficient activity of guanine nucleotide regulatory protein. *Am J Med* 1983; 74:545.
- 7-Carlson HE, Brickman AS. Blunted plasma cyclic adenosine monophosphate response to isoproterenol in pseudohypoparathyroidism. *J Clin Endocrinol Metab* 1983; 56:1323.
- 8-Mantovani, G., Spada, A. Mutations in the Gs alpha gene causing hormone resistance. *Best Pract. Res. Clin. Endocr. Metab.* 20: 501-513, 2006.

This article has been accepted for publication and undergone full peer review but has not been through the copyediting, typesetting, pagination and proofreading process, which may lead to differences between this version and the Version of Record. Please cite this article as: Kutlu E, Özgen İT, Cesur Y, Yeşil G. PSEUDOHYPOPARATHYROIDISM TYPE I A WITH NORMOCALCEMIA. *Bezmialem Science* 2018. DOI: 10.14235/bs.2018.2207

9-Downs, R. W., Jr., Levine, M. A., Drezner, M. K., Burch, W. M., Jr., Spiegel, A. M. Deficient adenylate cyclase regulatory protein in renal membranes from a patient with pseudohypoparathyroidism. *J. Clin. Invest.* 71: 231-235, 1983

10-Levine, M. A., Jap, T.-S., Hung, W. Infantile hypothyroidism in two sibs: an unusual presentation of pseudohypoparathyroidism type Ia. *J. Pediatr.* 107: 919-922, 1985.

11-Mantovani, G., Maghnie, M., Weber, G., De Menis, E., Brunelli, V., Cappa, M., Loli, P., Beck-Peccoz, P., Spada, A. Growth hormone-releasing hormone resistance in pseudohypoparathyroidism type Ia: new evidence for imprinting of the Gs-alpha gene. *J. Clin. Endocr. Metab.* 88: 4070-4074, 2003.

12-de Nanclares, G. P., Fernandez-Rebollo, E., Santin, I., Garcia-Cuartero, B., Gaztambide, S., Menendez, E., Morales, M. J., Pombo, M., Bilbao, J. R., Barros, F., Zazo, N., Ahrens, W., Juppner, H., Hiort, O., Castano, L., Bastepe, M. Epigenetic defects of GNAS in patients with pseudohypoparathyroidism and mild features of Albright's hereditary osteodystrophy. *J. Clin. Endocr. Metab.* 92: 2370-2373, 2007

13-Stirling, H. F., Barr, D. G. D., Kelnar, C. J. H. Familial growth hormone releasing factor deficiency in pseudopseudohypoparathyroidism. *Arch. Dis. Child.* 66: 533-535, 1991.

14-Breslau NA, Notman DD, Canterbury JM, Moses AM (1980) Studies on the attainment of normocalcemia in patients with pseudohypoparathyroidism. *Am J Med* 68: 856–860.

15-Ish-Shalom S, Rao LG, Levine MA, Fraser D, Kooh SW, Josse RG, McBroom R, Wong MM, Murray TM (1996) Normal parathyroid hormone responsiveness of bone-derived cells from a patient with pseudohypopar-

This article has been accepted for publication and undergone full peer review but has not been through the copyediting, typesetting, pagination and proofreading process, which may lead to differences between this version and the Version of Record. Please cite this article as: Kutlu E, Özgen İT, Cesur Y, Yeşil G. PSEUDOHYPOPARATHYROIDISM TYPE I A WITH NORMOCALCEMIA. *Bezmialem Science* 2018. DOI: 10.14235/bs.2018.2207

©Copyright 2018 by Bezmialem Vakif University - Available online at www.bezmialemscience.org

16-Hewitt, M., Chambers, T. L. Early presentation of pseudohypoparathyroidism. *J. Roy. Soc. Med.* 81: 666-667, 1988.

17-Izraeli, S., Metzker, A., Horev, G., Karmi, D., Merlob, P., Farfel, Z. Albright hereditary osteodystrophy with hypothyroidism, normocalcemia, and normal Gs protein activity: a family presenting with congenital osteoma cutis. *Am. J. Med. Genet.* 43: 764-767, 1992.

18-Zung, A., Herzenberg, J. E., Chalew, S. A. Radiological case of the month. *Arch. Pediat. Adolesc. Med.* 150: 643-644, 1996

19-Germain-Lee EL, Groman J, Crane JL, Jan deBeur SM, Levine MA: Growth hormone deficiency in pseudohypoparathyroidism type 1a: another manifestation of multihormone resistance. *J Clin Endocrinol Metab* 2003; 88:4059–4069.

20- Mantovani G, Bondioni S, Linglart A, Maghnie M, Cisternino M, Corbetta S, Lania AG, Beck-Peccoz P, Spada A: Genetic analysis and evaluation of resistance to thyrotropin and growth hormone-releasing hormone in pseudohypoparathyroidism type 1b. *J Clin Endocrinol Metab* 2007; 92: 3738–3742.

21-Weisman Y, Golander A, Spierer Z, Farfel Z: Pseudohypoparathyroidism type 1a presenting as congenital hypothyroidism. *J Pediatr* 1985; 107: 413–415.

22- Ozbey N (2001) Pseudohypoparathyroidism with normocalcemia. *J Endocrinol Invest* 24: 642–643.

23- Thiele S, Werner R, Ahrens W, Hoppe U, Marschke C, Staedt P, Hiort O (2007) A disruptive mutation in exon 3 of the GNAS gene with Albright hereditary osteodystrophy, normocalcemic

This article has been accepted for publication and undergone full peer review but has not been through the copyediting, typesetting, pagination and proofreading process, which may lead to differences between this version and the Version of Record. Please cite this article as: Kutlu E, Özgen İT, Cesur Y, Yeşil G. PSEUDOHYPOPARATHYROIDISM TYPE I A WITH NORMOCALCEMIA. *Bezmialem Science* 2018. DOI: 10.14235/bs.2018.2207

©Copyright 2018 by Bezmialem Vakif University - Available online at www.bezmialemscience.org

pseudohypoparathyroidism, and selective long transcript variant G α -L deficiency. *J Clin Endocrinol Metab* 92: 1764–1768.

24- Tamada Y, Kanda S, Suzuki H, Tajima T, Nishiyama T: A Pseudohypoparathyroidism Type Ia Patient with Normocalcemia. *Endocrine Journal* 2008, 55 (1), 169–173

25- Zerwekh JE, Breslau NA. (1986) Human placental production of 1 alpha,25-dihydroxyvitamin D₃: biochemical characterization and production in normal subjects and patients with pseudohypoparathyroidism. *J Clin Endocrinol Metab* 62: 192–196.

26- Murray TM, Rao LG, Wong MM, Waddell JP, McBroom R, Tam CS, Rosen F, Levine MA (1993) Pseudohypoparathyroidism with osteitis fibrosa cystica: direct demonstration of skeletal responsiveness to parathyroid hormone in cells cultured from bone. *J Bone Miner Res* 8: 83–91.

This article has been accepted for publication and undergone full peer review but has not been through the copyediting, typesetting, pagination and proofreading process, which may lead to differences between this version and the Version of Record. Please cite this article as: Kutlu E, Özgen İT, Cesur Y, Yeşil G. PSEUDOHYPOPARATHYROIDISM TYPE I A WITH NORMOCALCEMIA. *Bezmialem Science* 2018. DOI: 10.14235/bs.2018.2207

©Copyright 2018 by Bezmialem Vakif University - Available online at www.bezmialemscience.org

Table 1.

Hemoglobin (g/dl)*	12.9 (11 - 13)**	ALT (U/L)	15 (8.7 – 39)
MCV (fL)	85.6 (75 – 90)	AST (U/L)	192 (100 – 500)
Platelet (10*3 u/L)	227 (142 – 424)	ft4 (pmol/L)	8.71 (11.2 – 18.6)
Leucocyte (10*3 u/L)	7.2 (6 – 17)	TSH (mIU/L)	9.2 (0.51-4.82)
Sodium (mmol/L)	140 (139 – 146)	Calcium (mg/dl)	9.7 (8.8-10.8)
Potassium (mmol/L)	4.4 (4.1 – 5.3)	Phosphorus (mg/dl)	5.8 (3.78-6.19)
Chlorine (mmol/L)	105 (98 –106)	ALP (U/L)	205 (135-537)
BUN (mg/dl)	12.5 (5.1 – 16.8)	PTH (pg/ml)	436.9 (15-68.3)
Creatine (mg/dl)	0.44 (0.35 – 0.59)	25 OH vit D (ng/ml)	28 (20-70)
Fasting Glucose (mg/dl)	80 (50-80)	IGF-1 (ng/ml)	197 (51-303)

MCV: mean cell volume, BUN: blood urea nitrogen, AST: aspartate aminotransferase, ALT: alanine aminotransferase, ft4: free tetraiodothyronine, TSH: thyroid stimulating hormone ALP: alkaline phosphatase, IGF-1: insuline like growth factor-1

*Laboratory measurement units; **Reference Values

This article has been accepted for publication and undergone full peer review but has not been through the copyediting, typesetting, pagination and proofreading process, which may lead to differences between this version and the Version of Record. Please cite this article as: Kutlu E, Özgen İT, Cesur Y, Yeşil G. PSEUDOHYPOPARATHYROIDISM TYPE I A WITH NORMOCALCEMIA. *Bezmialem Science* 2018. DOI: 10.14235/bs.2018.2207



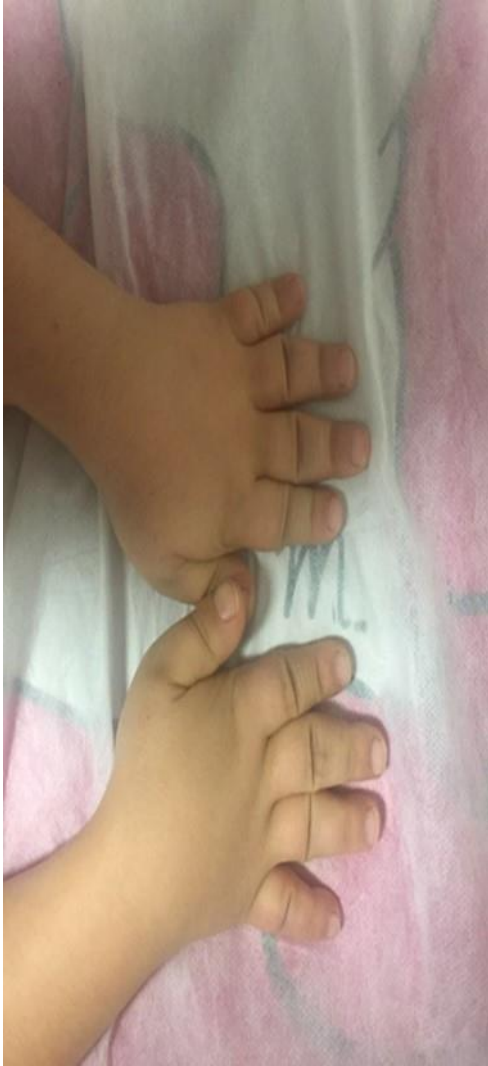

Figure 1

This article has been accepted for publication and undergone full peer review but has not been through the copyediting, typesetting, pagination and proofreading process, which may lead to differences between this version and the Version of Record. Please cite this article as: Kutlu E, Özgen İT, Cesur Y, Yeşil G. PSEUDOHYPOPARATHYROIDISM TYPE I A WITH NORMOCALCEMIA. Bezmialem Science 2018. DOI: 10.14235/bs.2018.2207



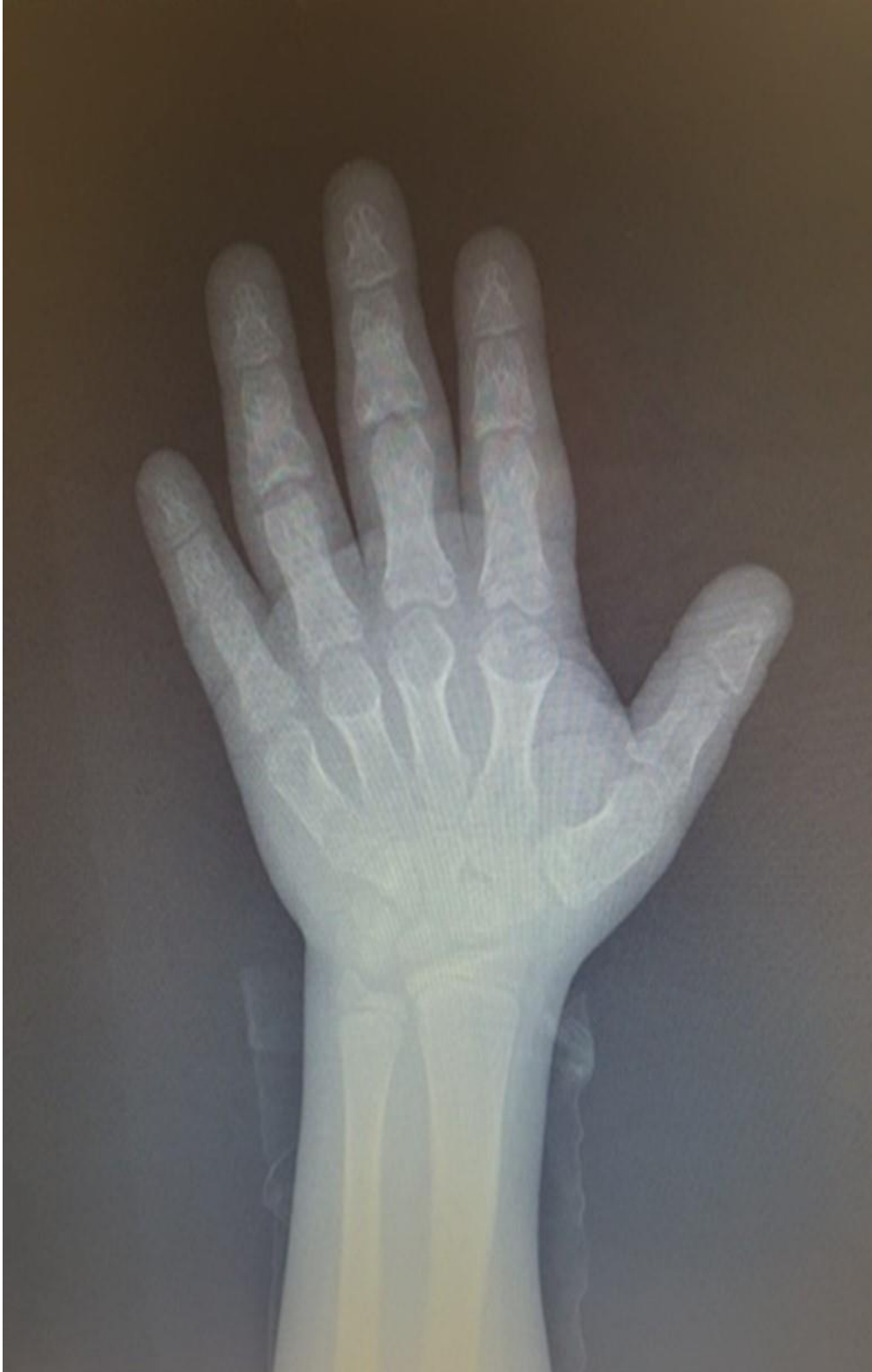

Figure 3

This article has been accepted for publication and undergone full peer review but has not been through the copyediting, typesetting, pagination and proofreading process, which may lead to differences between this version and the Version of Record. Please cite this article as: Kutlu E, Özgen İT, Cesur Y, Yeşil G. PSEUDOHYPOPARATHYROIDISM TYPE I A WITH NORMOCALCEMIA. Bezmialem Science 2018. DOI: 10.14235/bs.2018.2207

©Copyright 2018 by Bezmialem Vakif University - Available online at www.bezmialemscience.org